WSCP PROTOCOL FOR INJURIES IN NON-MOBILE CHILDREN Health Professional Management of Suspected Birth Mark

Professional observes a skin lesion/mark which they suspect is a birth mark.

Examples are:

- Stork Mark
- Congenital Dermal Melanocytosis (known as Blue-Grey Spots)
- Haemangioma

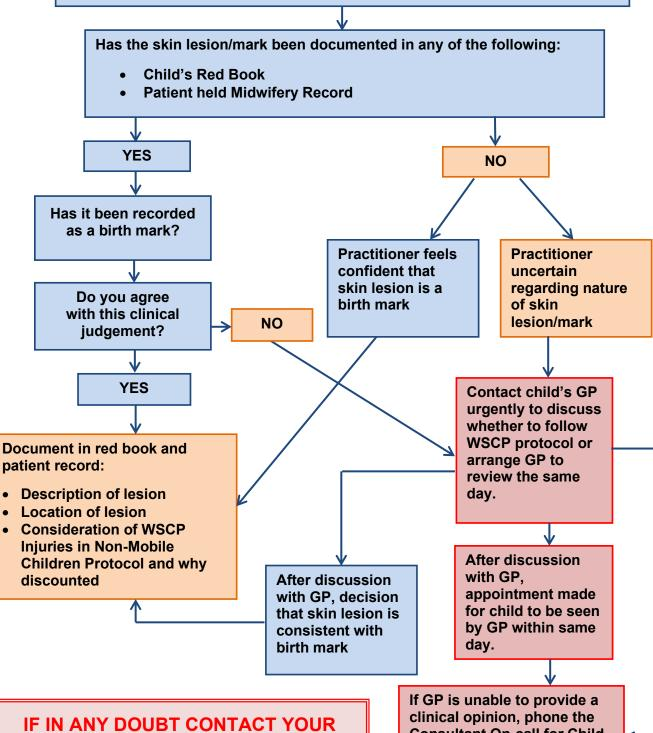

F IN ANY DOUBT CONTACT YOUR TRUST SAFEGUARDING TEAM FOR ADVICE clinical opinion, phone the Consultant On-call for Child Protection to discuss next steps:

Mon-Fri, 9am - 4pm T: 01942 264059 Out of Hours & Weekends

T: 01942 244000

Wigan Safeguarding Children's Partnership February 2025